



ACADÉMIE NATIONALE
DE CHIRURGIE DENTAIRE

Séance des nouveaux membres

Jeudi 15 octobre 2026

L'anatomie clinique au service d'une pratique chirurgicale sereine

Docteur Sophie VEYRE

Docteur en chirurgie dentaire
Spécialiste qualifié en Chirurgie Orale
Ancien interne des hôpitaux
Maître de conférences des Universités
Praticien hospitalier
Docteur de l'Université Lyon 1



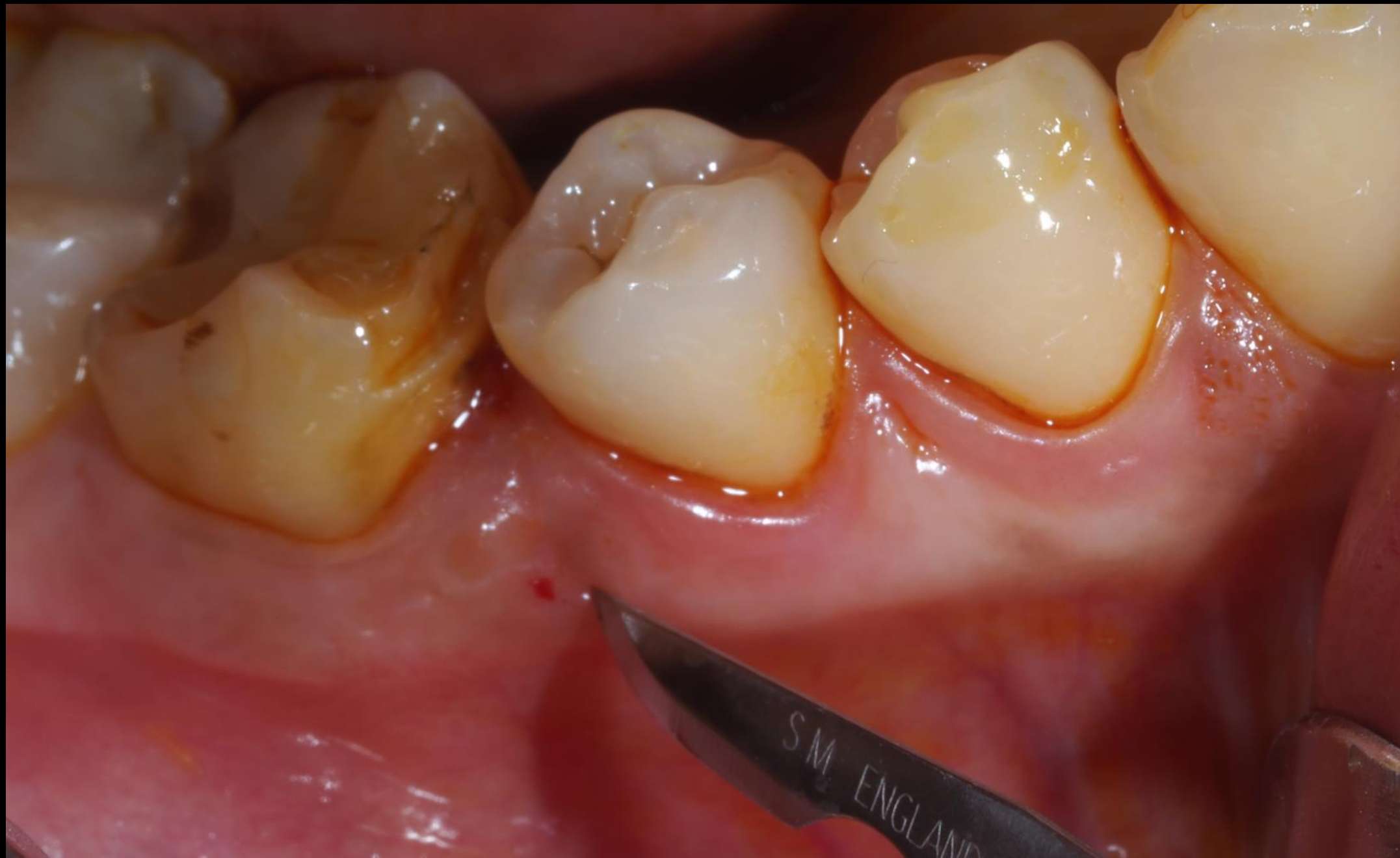

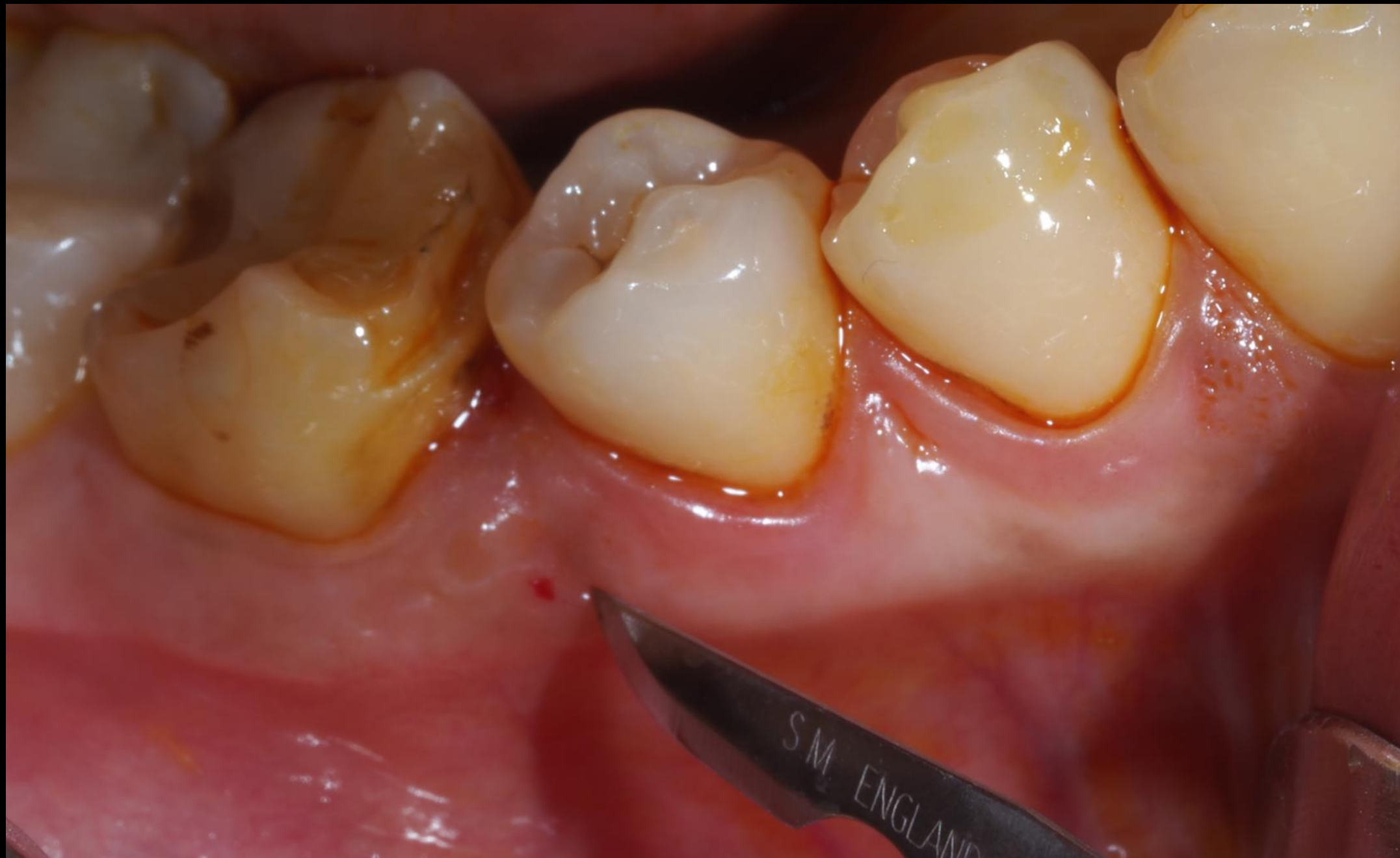

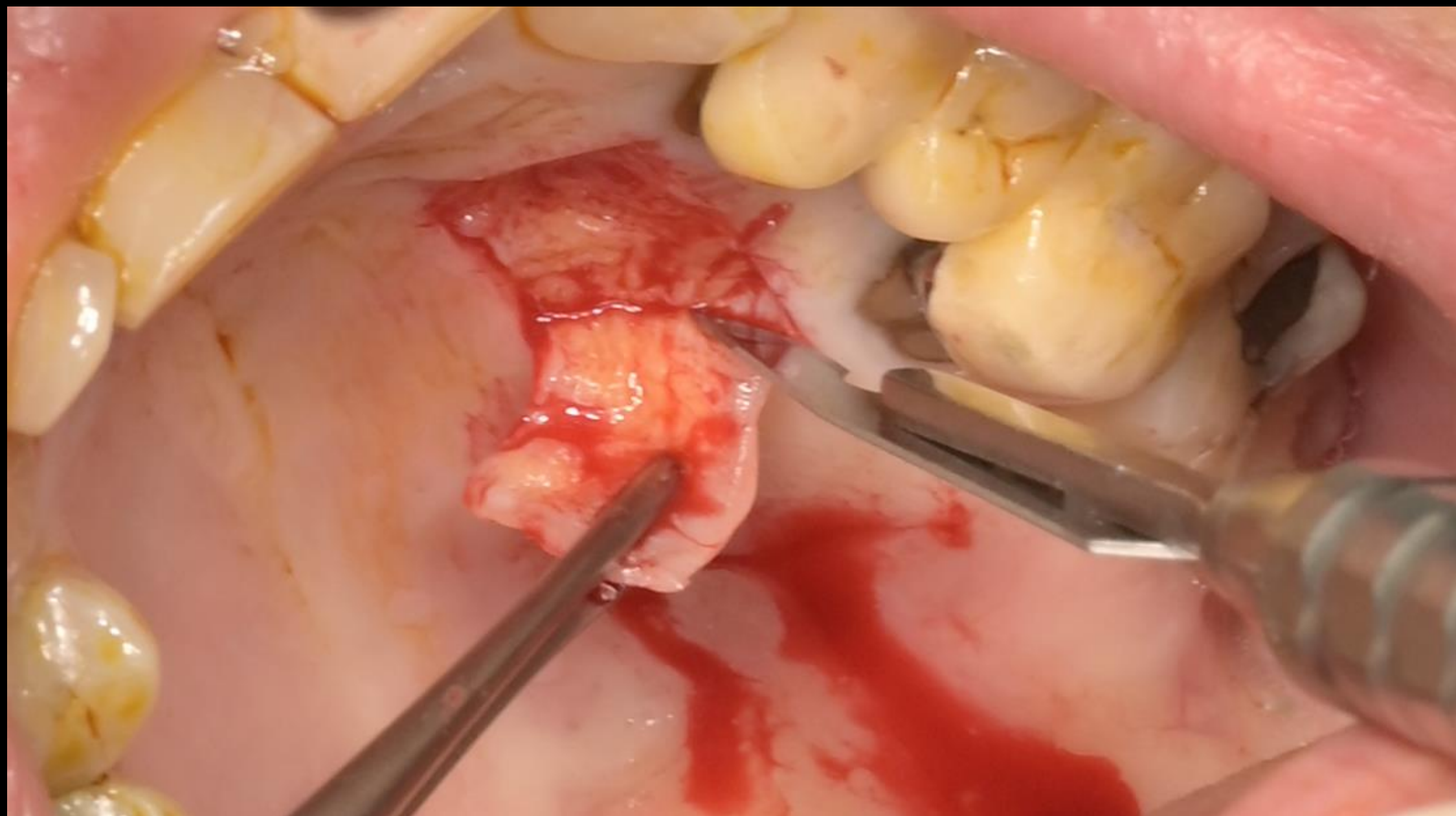

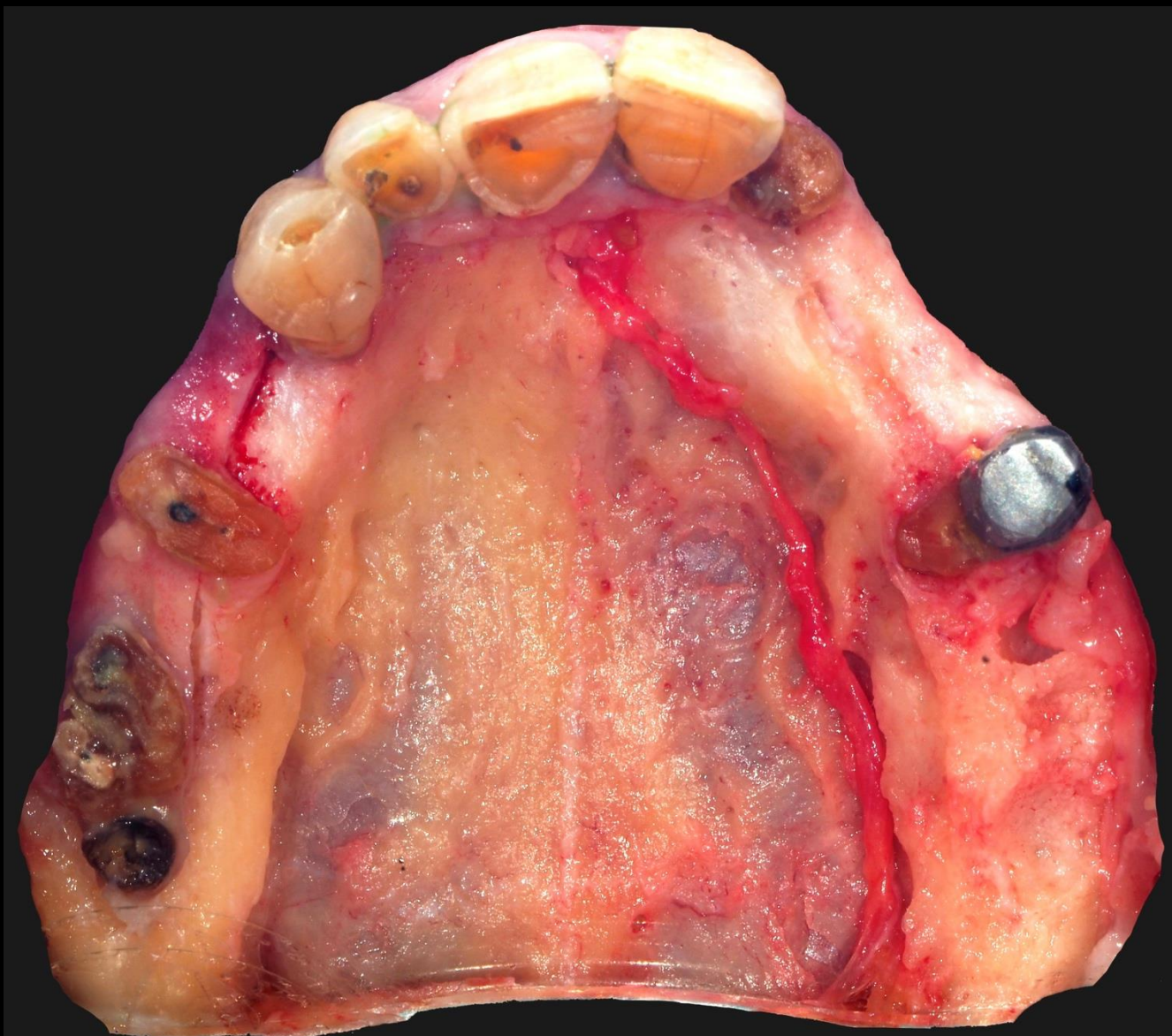

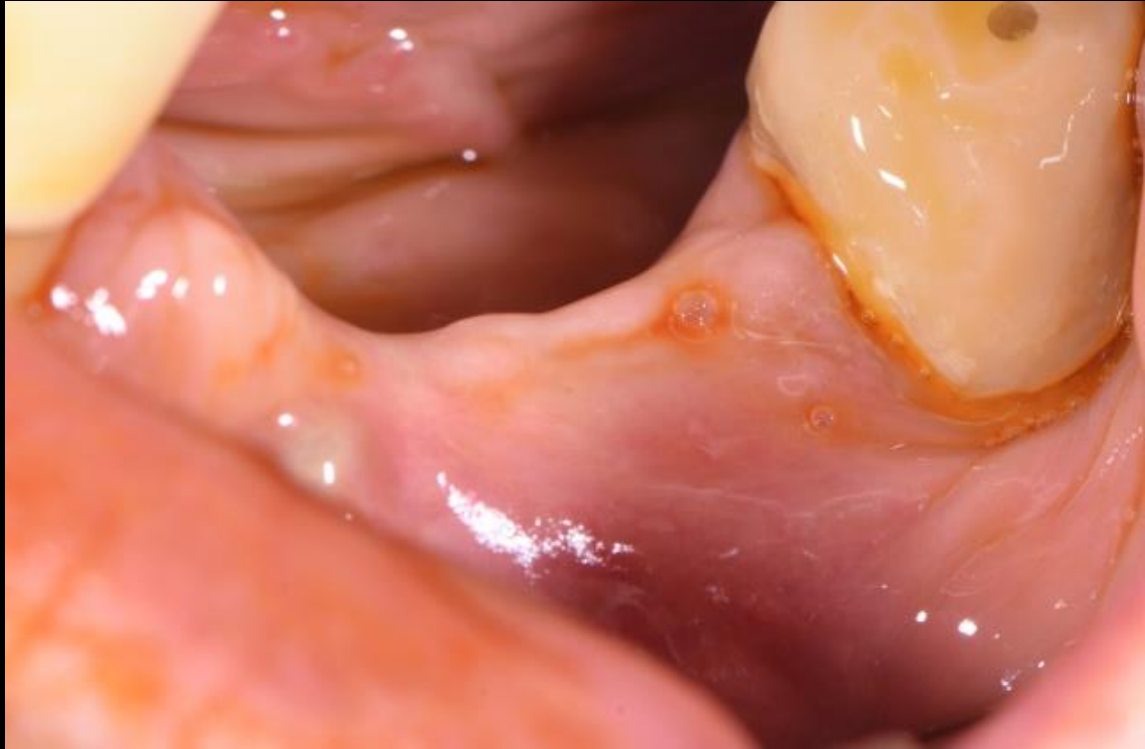

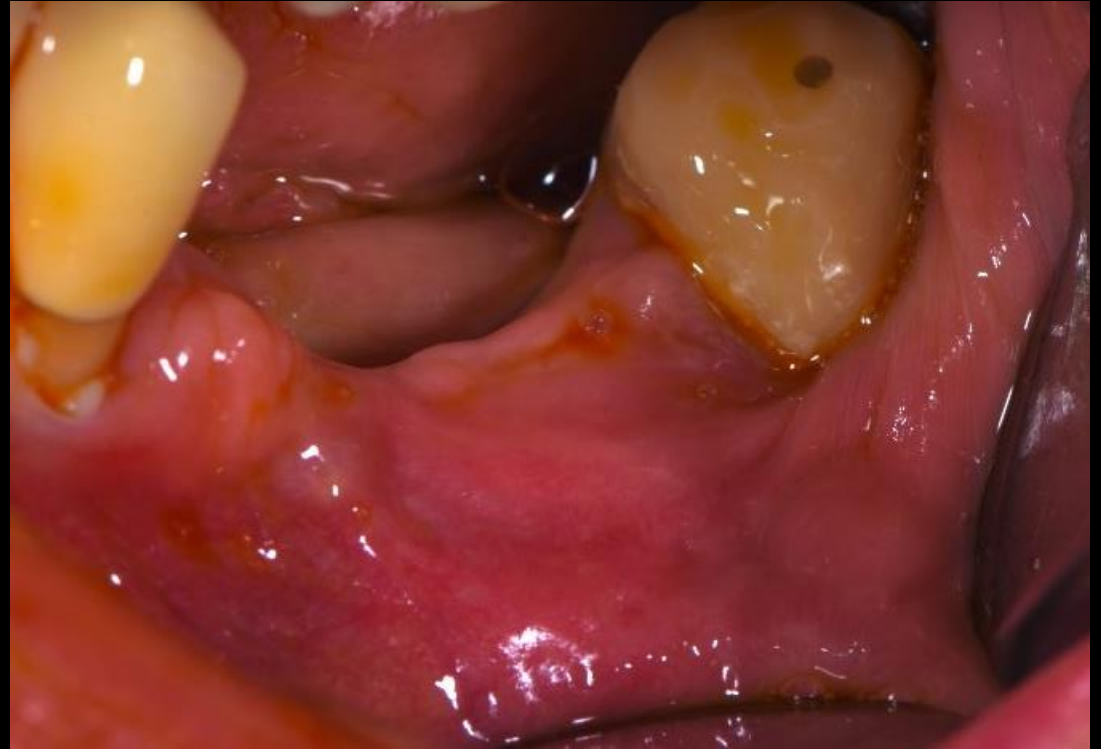

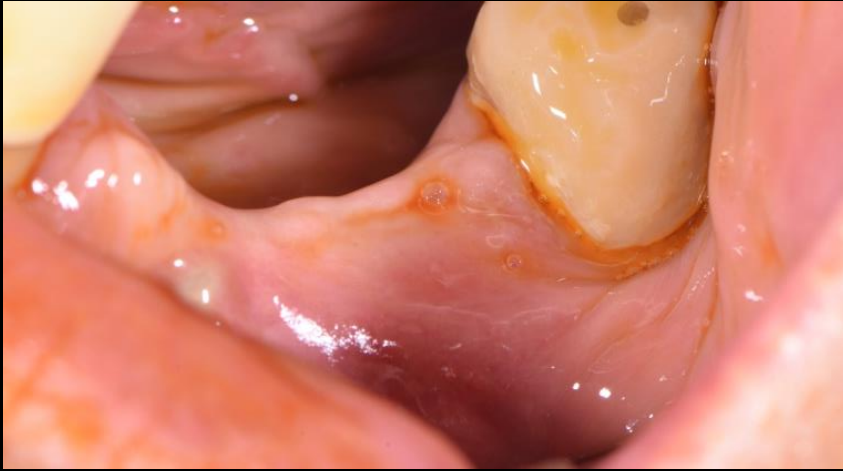

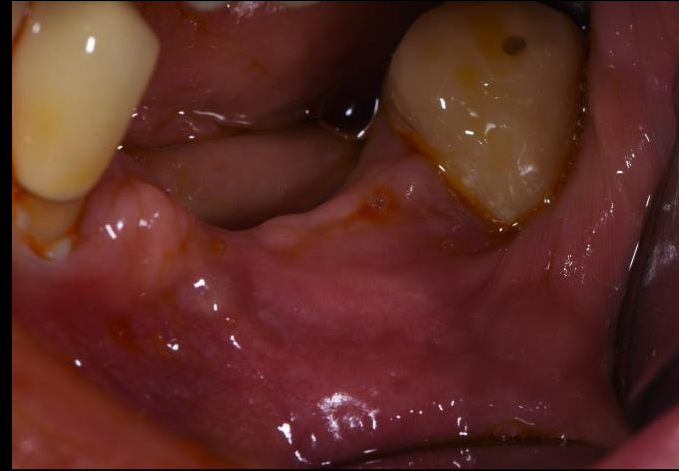

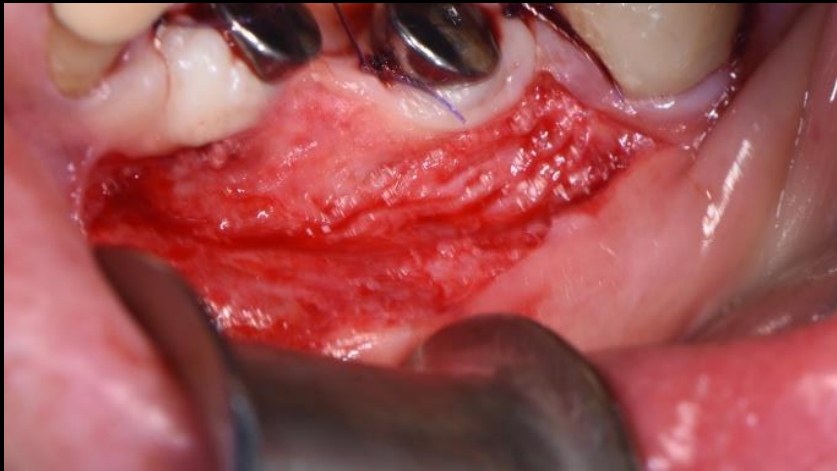

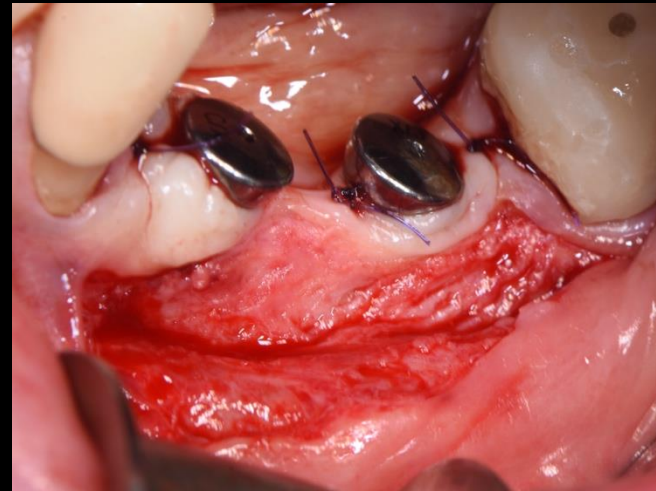

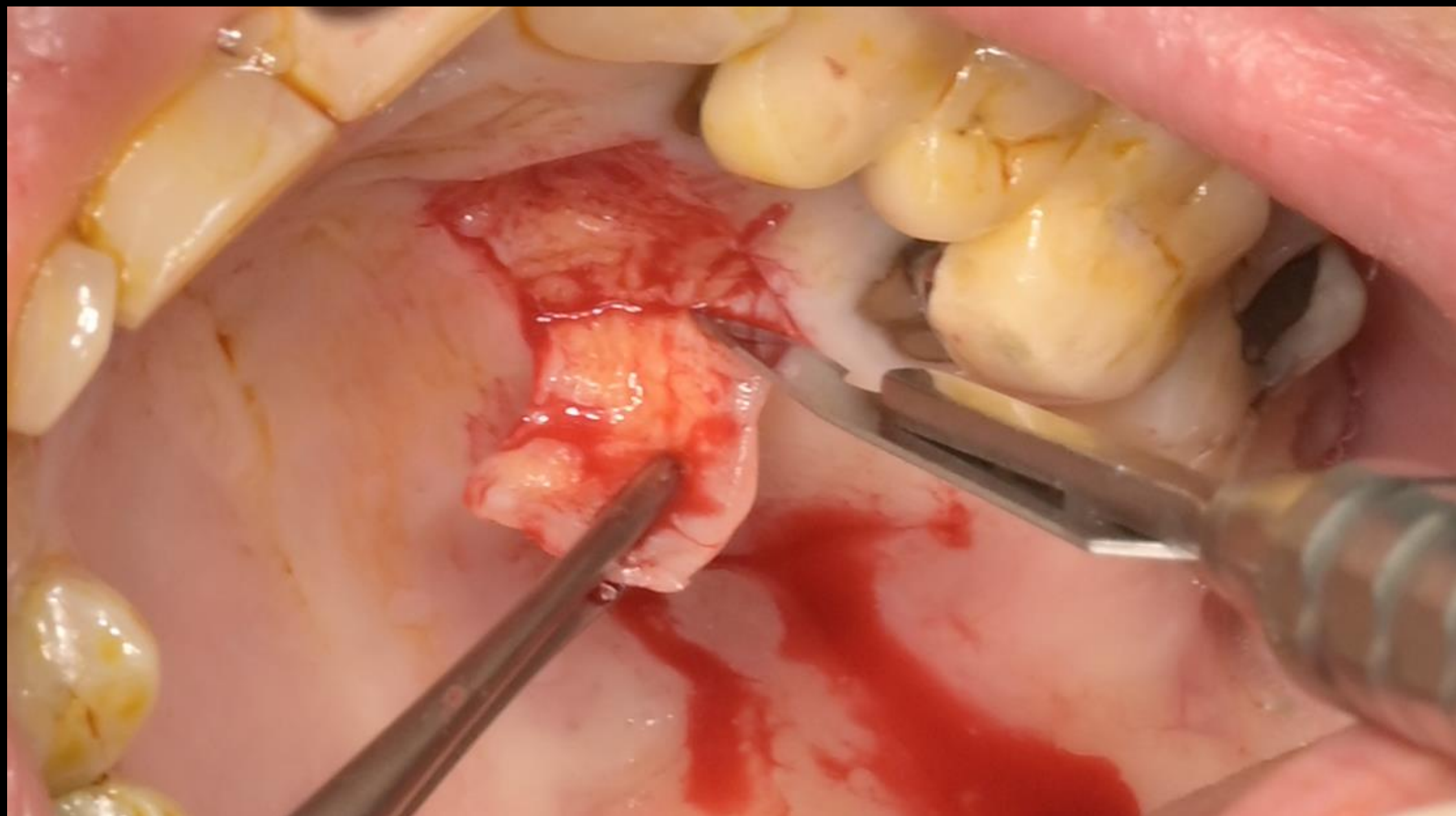

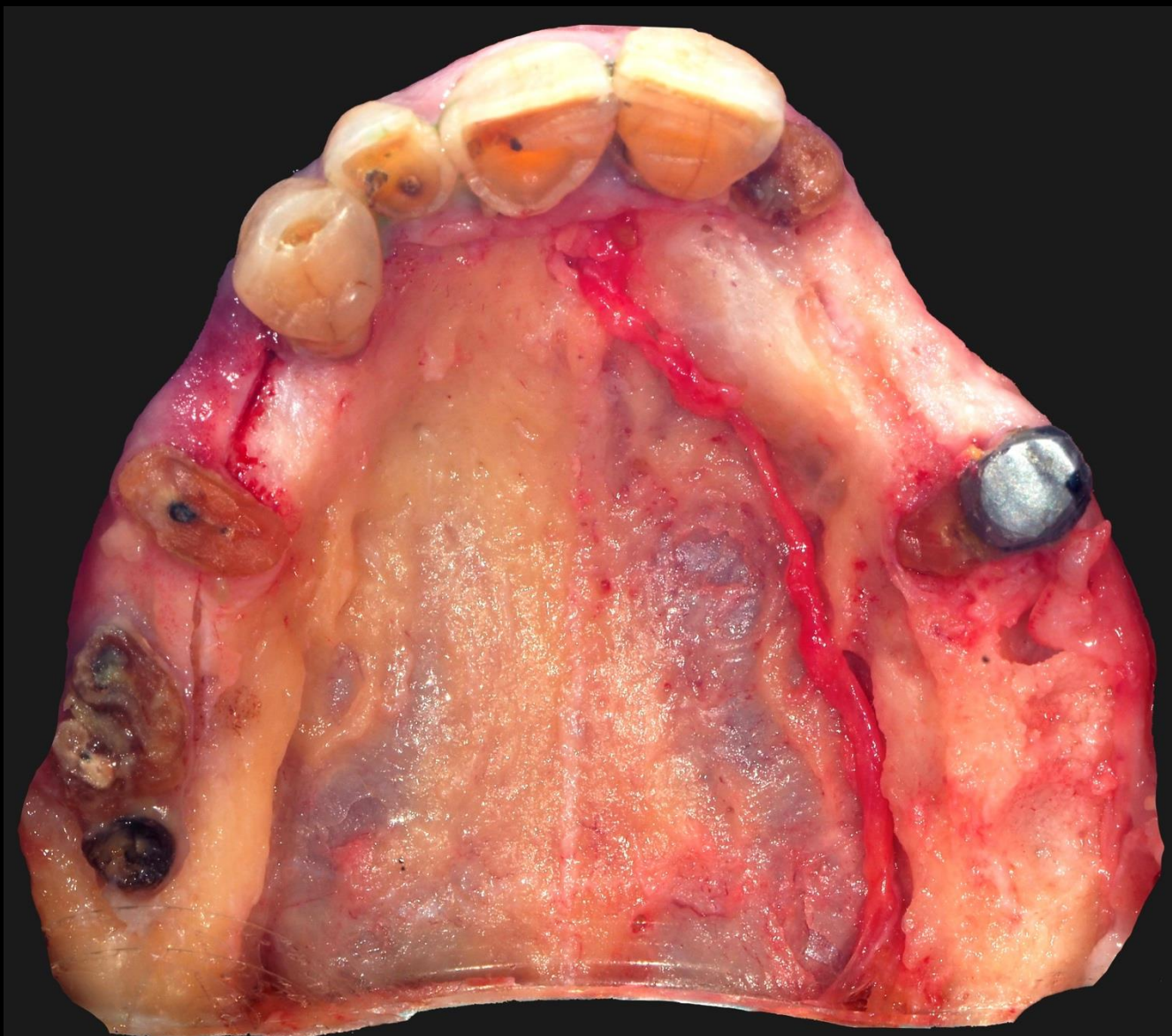

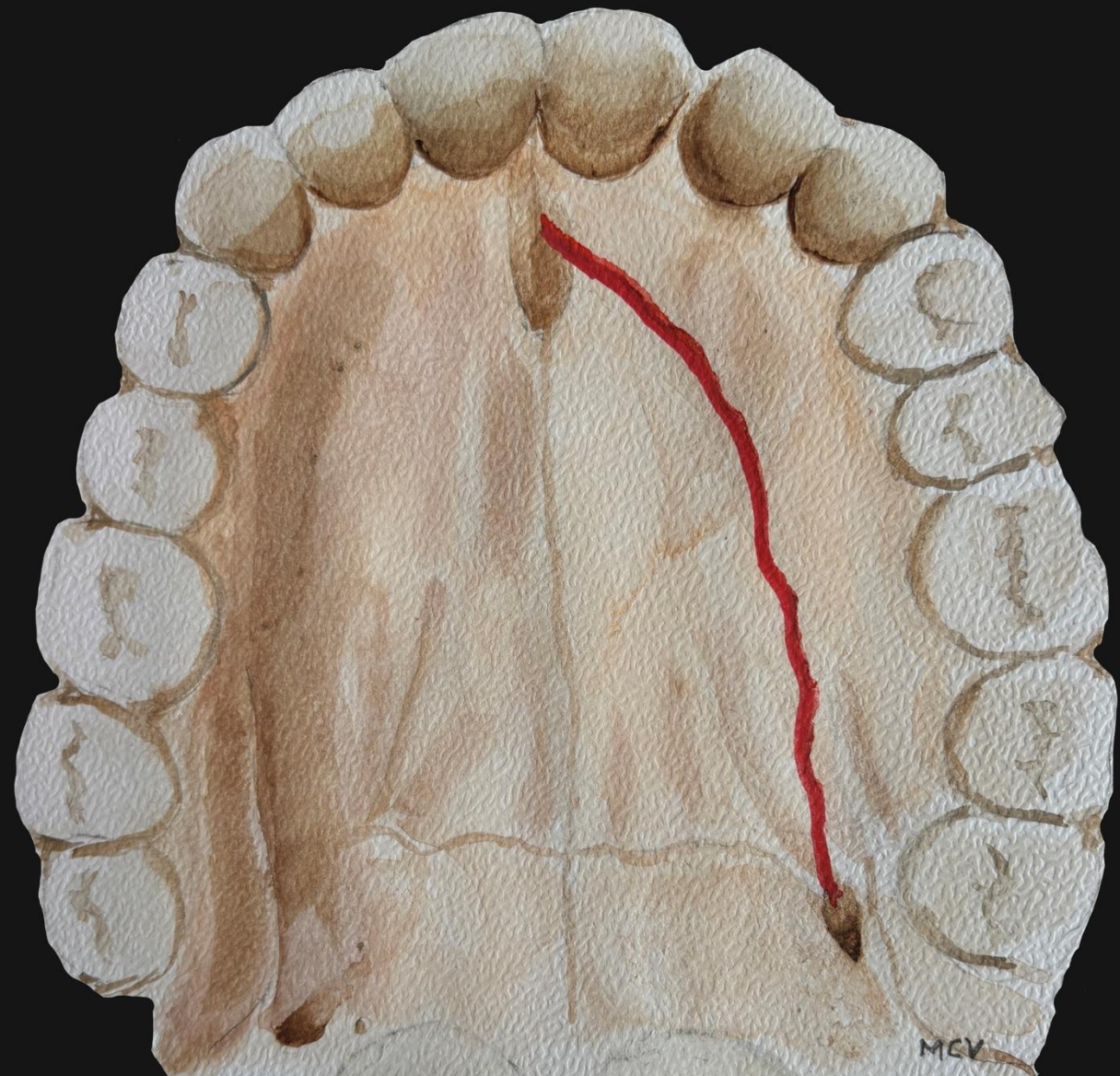

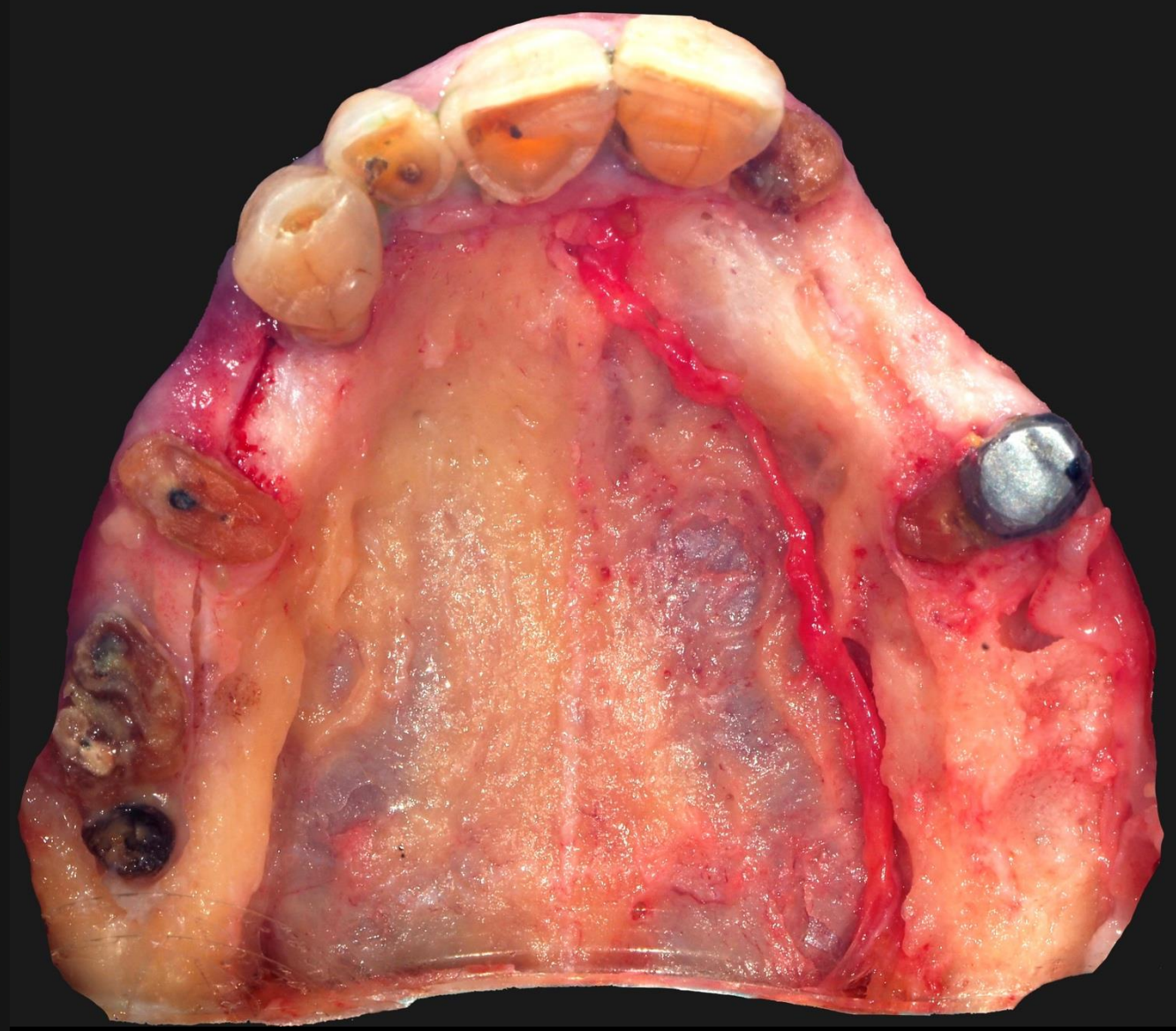

What Is the Safety Zone for Palatal Soft Tissue Graft Harvesting Based on the Locations of the Greater Palatine Artery and Foramen? A Systematic Review

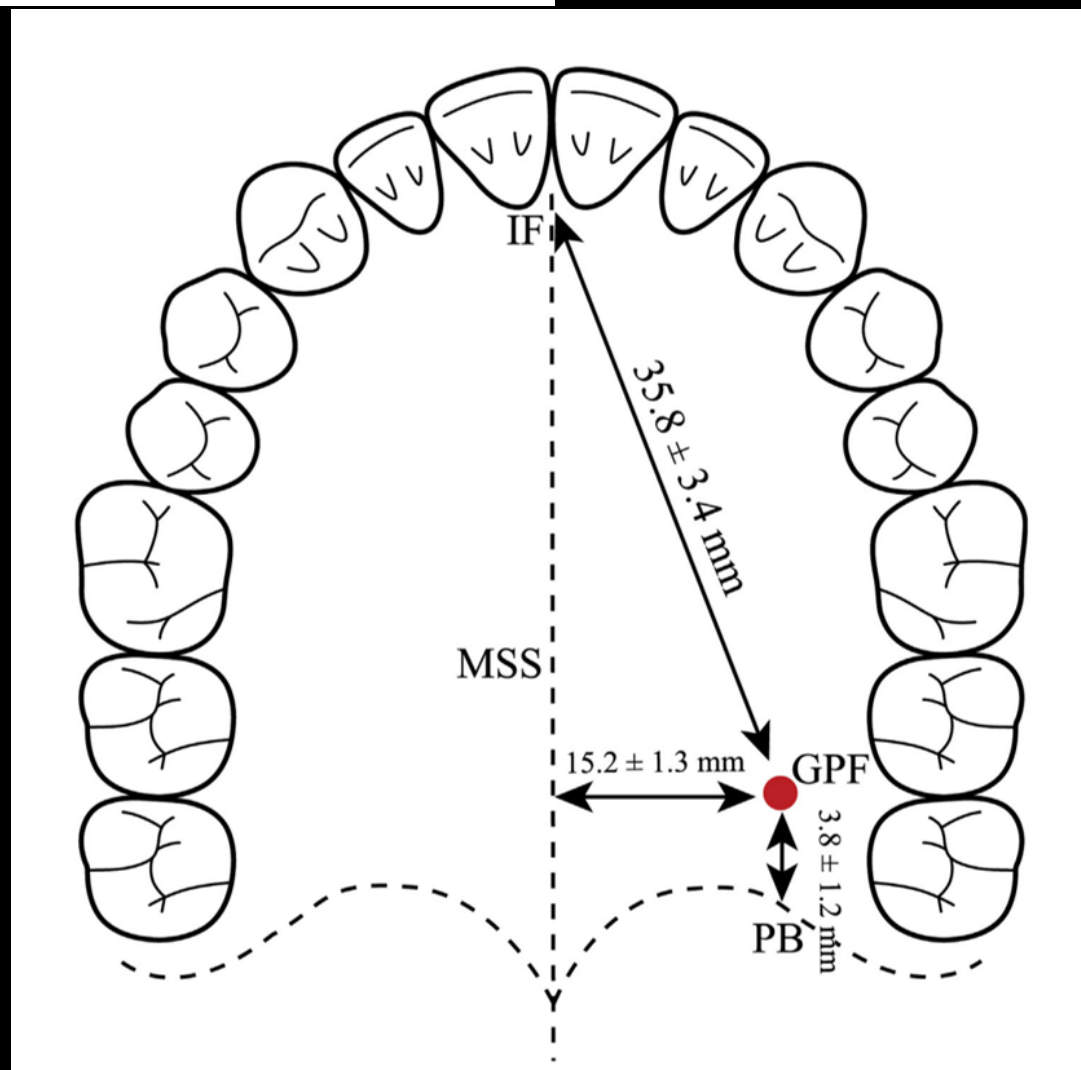

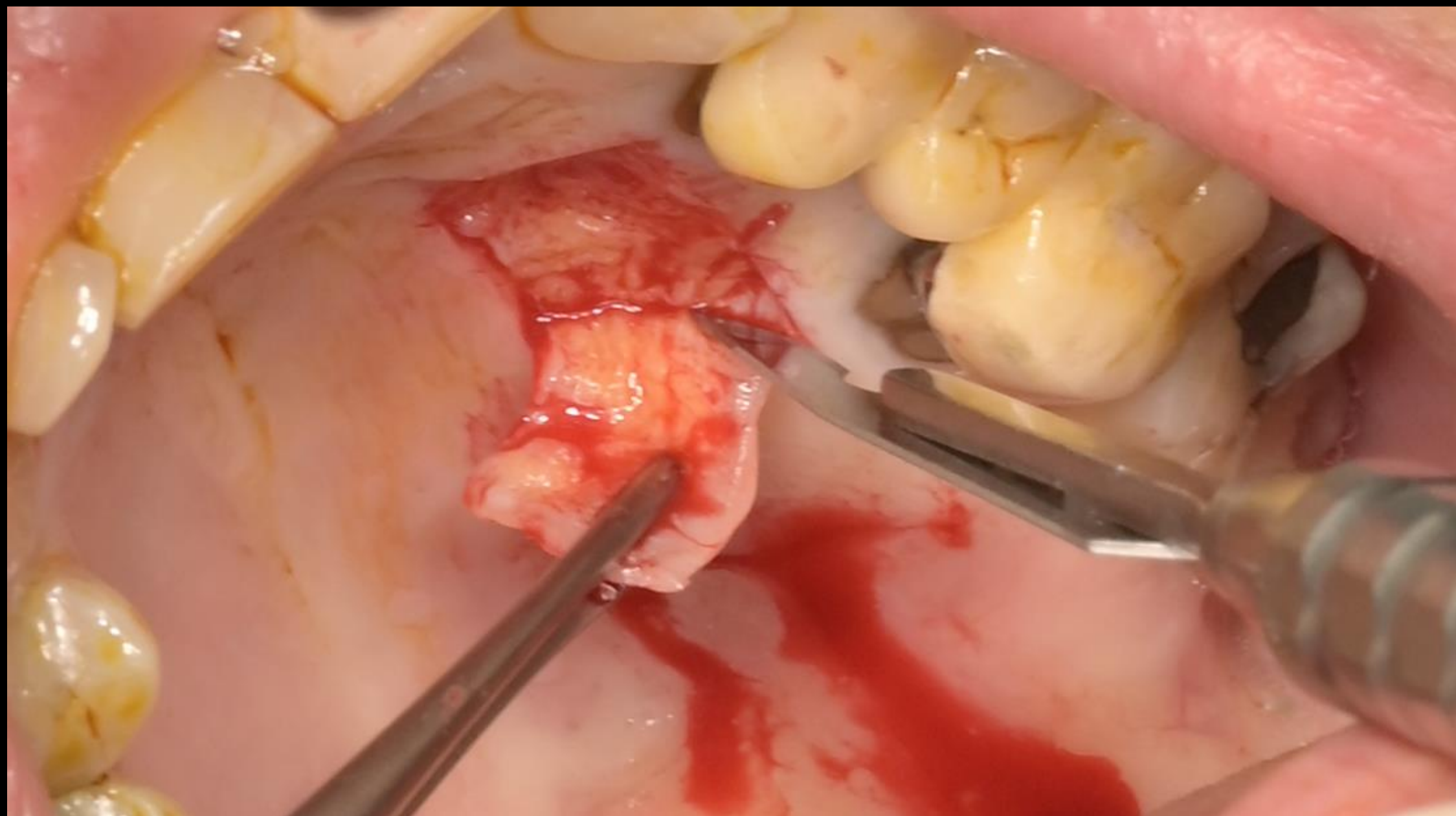

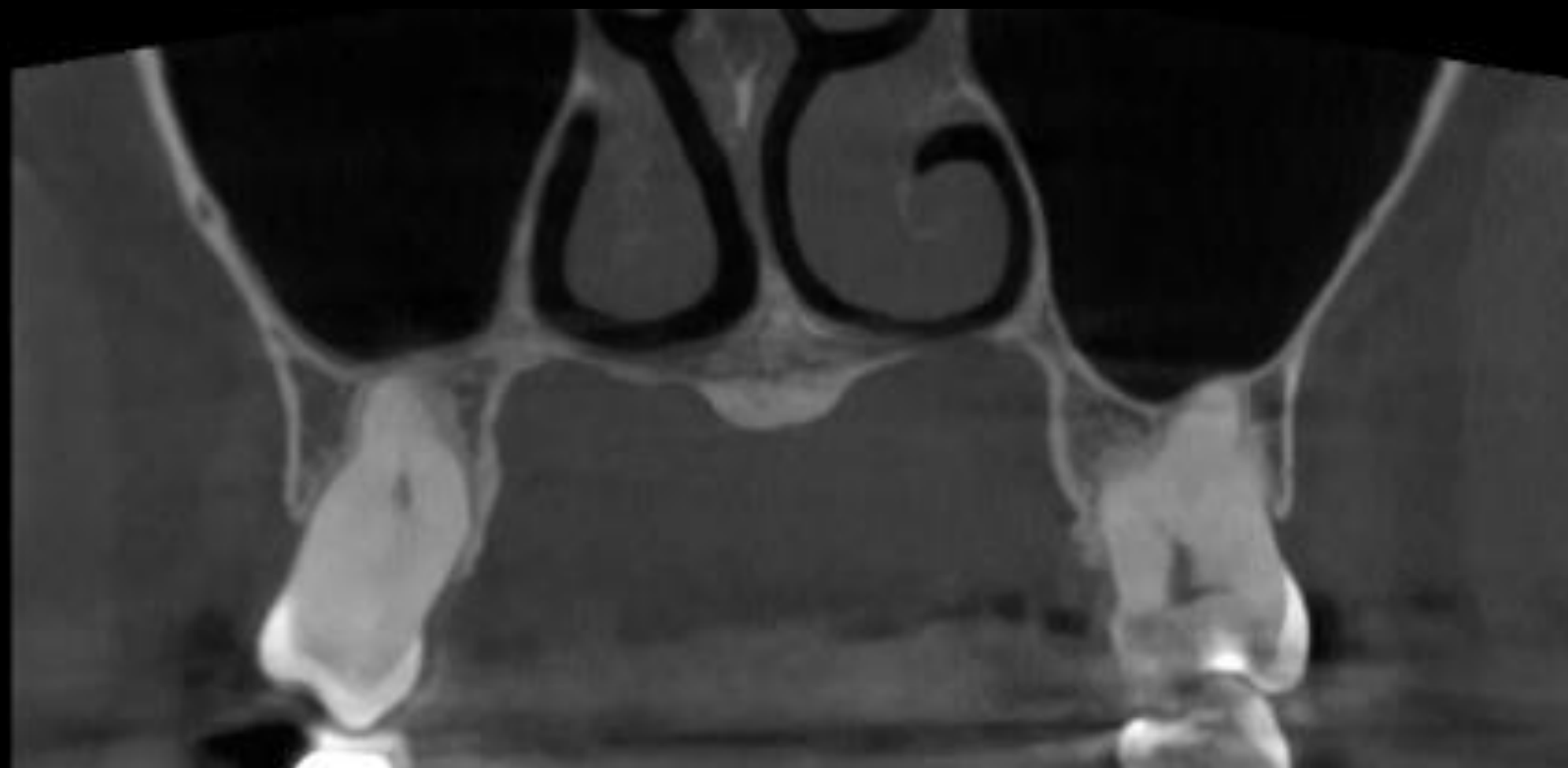

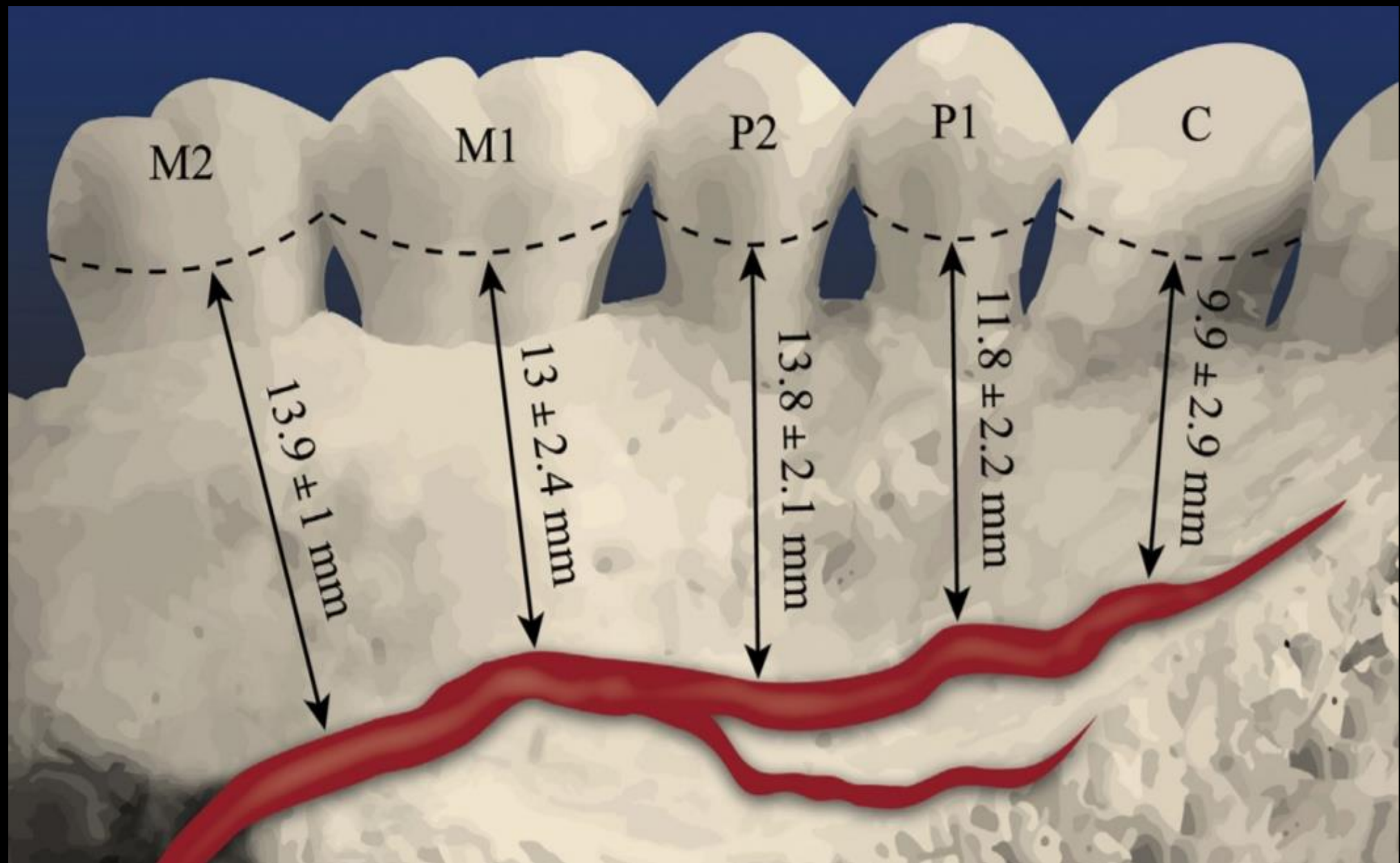

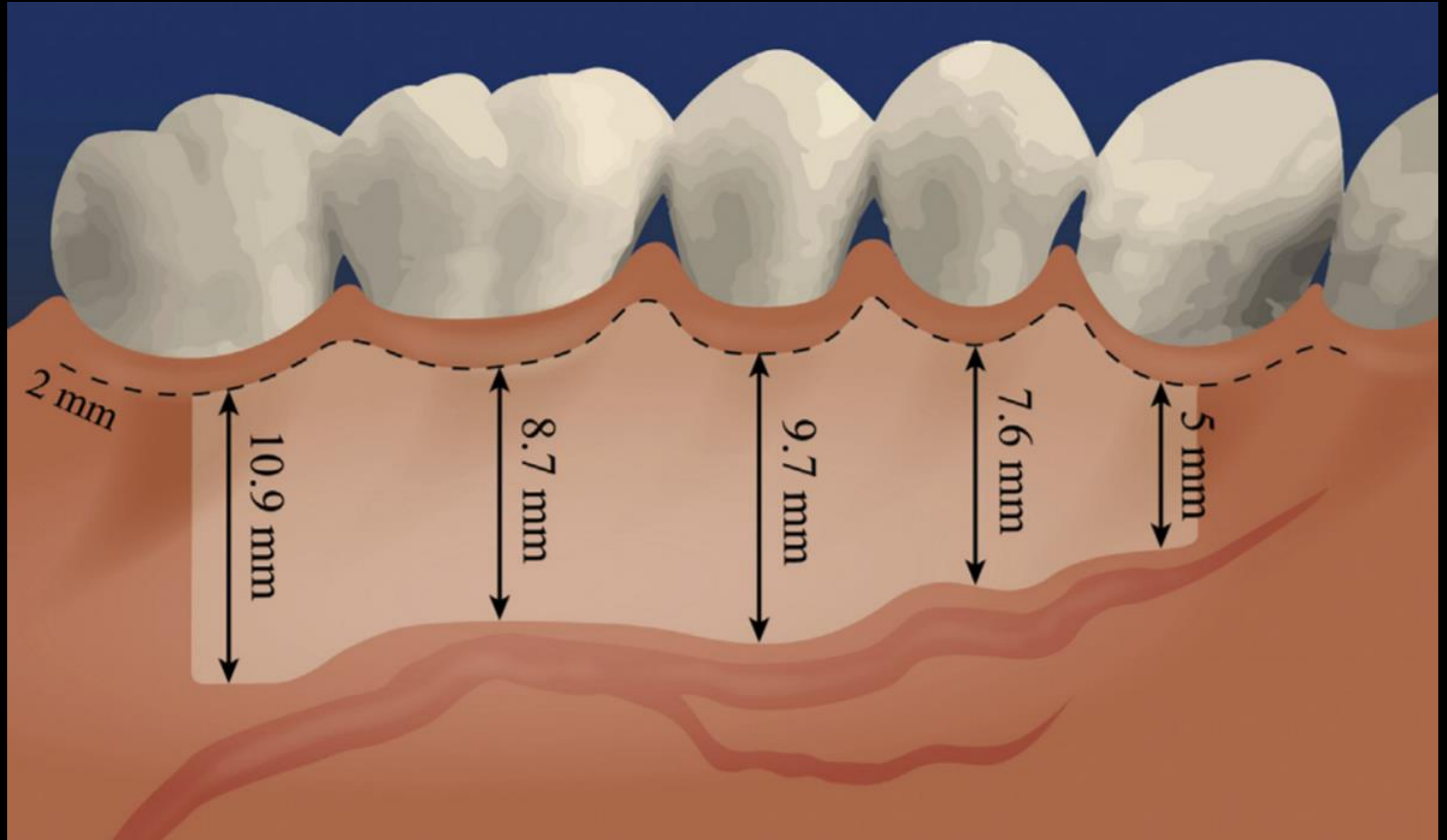

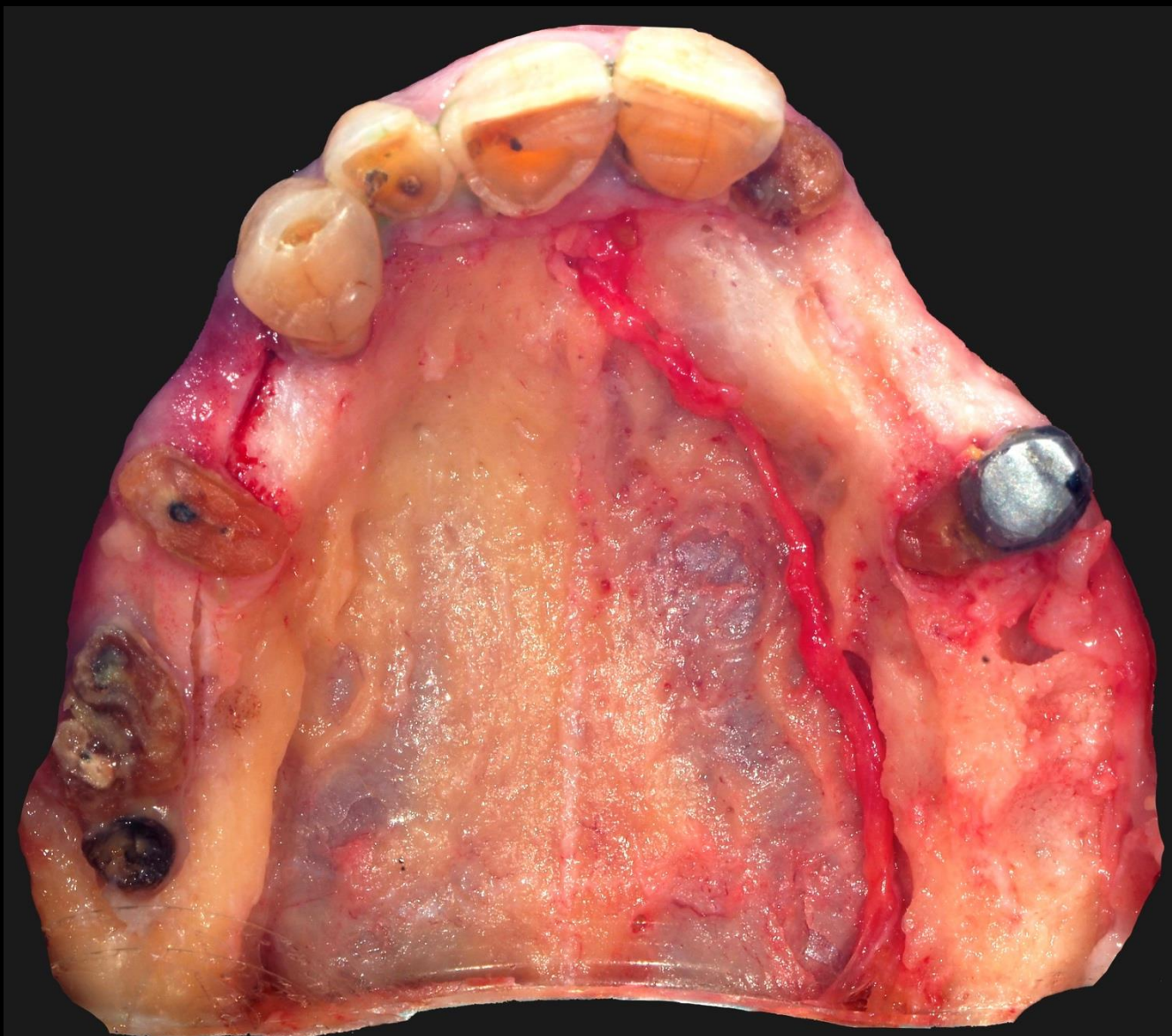

EPITHELIUM KERATINISE

EPITHELIUM KERATINISE

TISSU CONJONCTIF

EPITHELIUM KERATINISE

TISSU CONJONCTIF

EPITHELIUM KERATINISE

Lamina propria

Couche sous-muqueuse

EPITHELIUM KERATINISE	EPITHELIUM KERATINISE	EPITHELIUM KERATINISE
TISSU CONJONCTIF	Lamina propria	Lamina propria
	Couche sous-muqueuse	Glandes salivaires accessoires T adipeux palatines

EPITHELIUM KERATINISE	EPITHELIUM KERATINISE	EPITHELIUM KERATINISE
TISSU CONJONCTIF	Lamina propria	Lamina propria
	Couche sous-muqueuse	Glandes salivaires accessoires T adipeux palatines

EPITHELIUM KERATINISE	EPITHELIUM KERATINISE	EPITHELIUM KERATINISE
TISSU CONJONCTIF	Lamina propria	Lamina propria
	Couche sous-muqueuse	Glandes salivaires accessoires T adipeux palatines
		OS











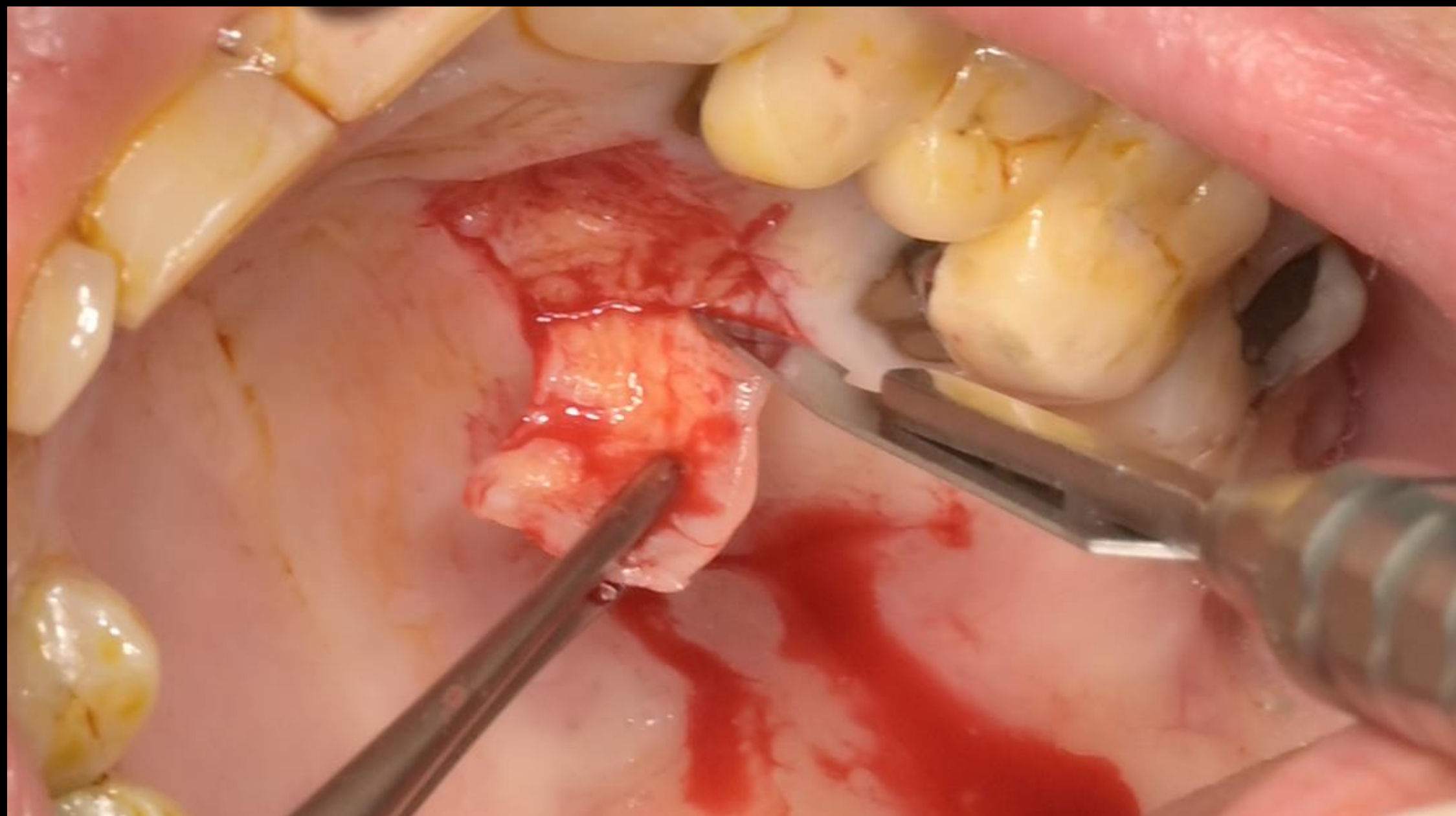

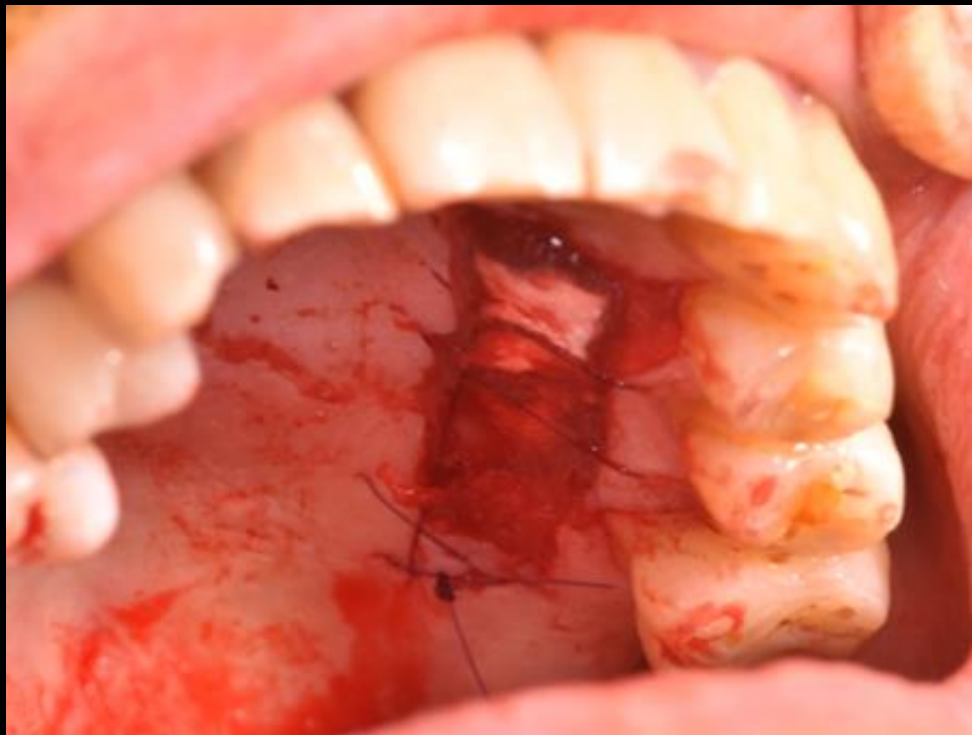

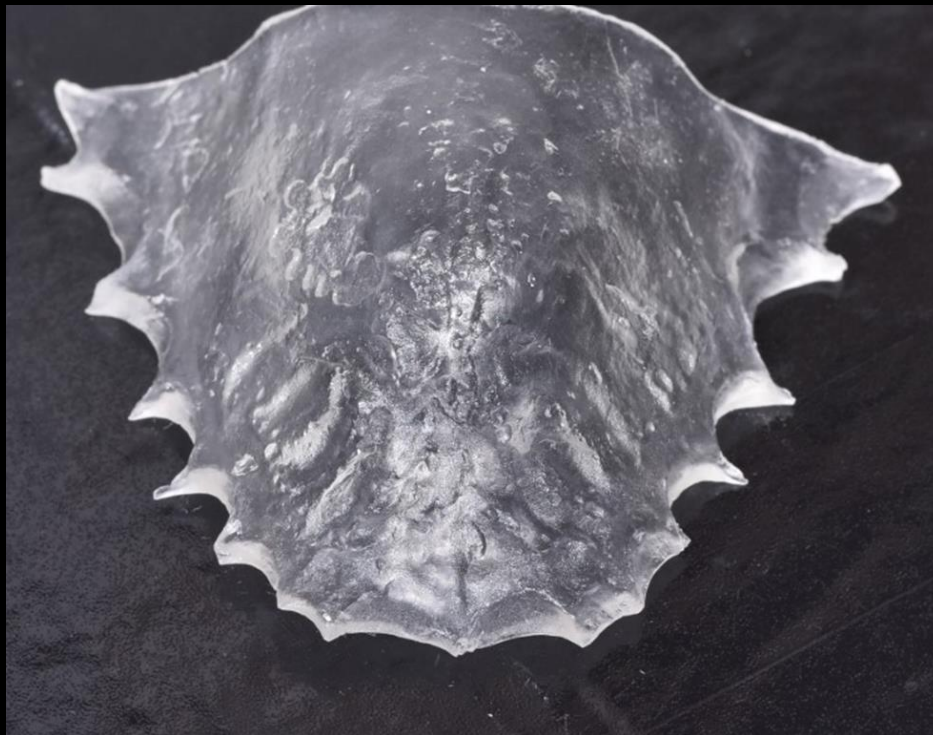

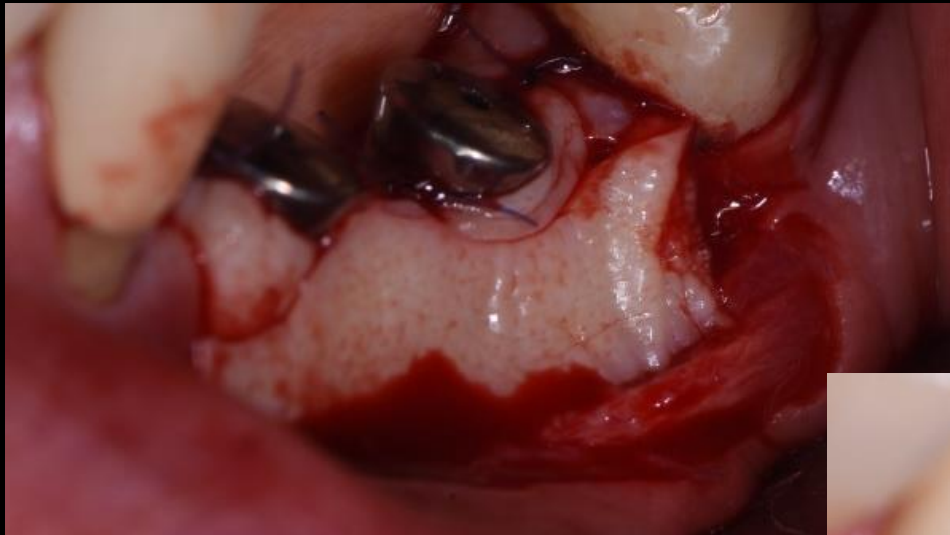

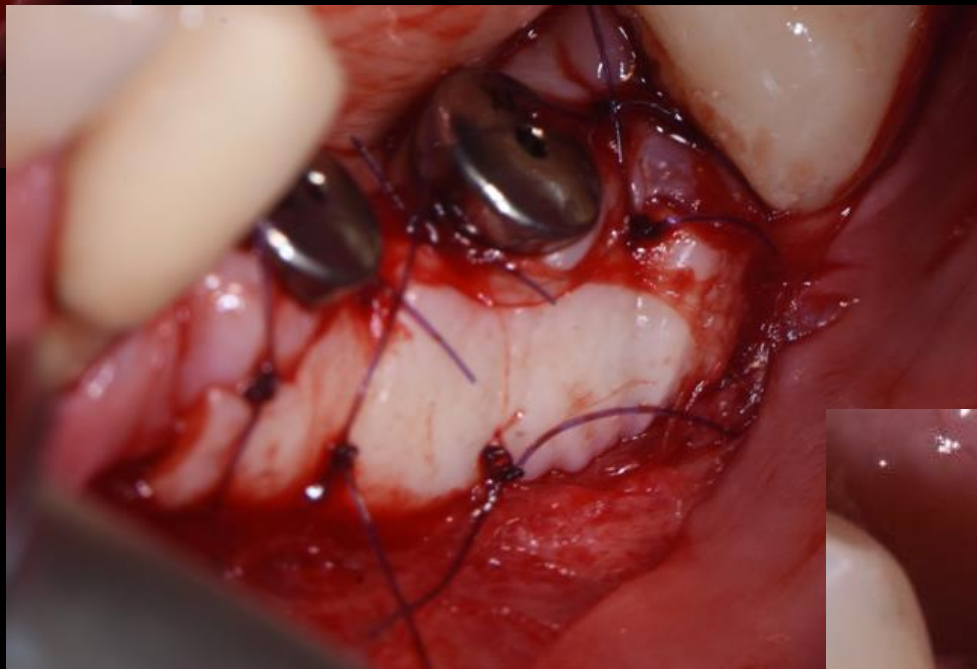

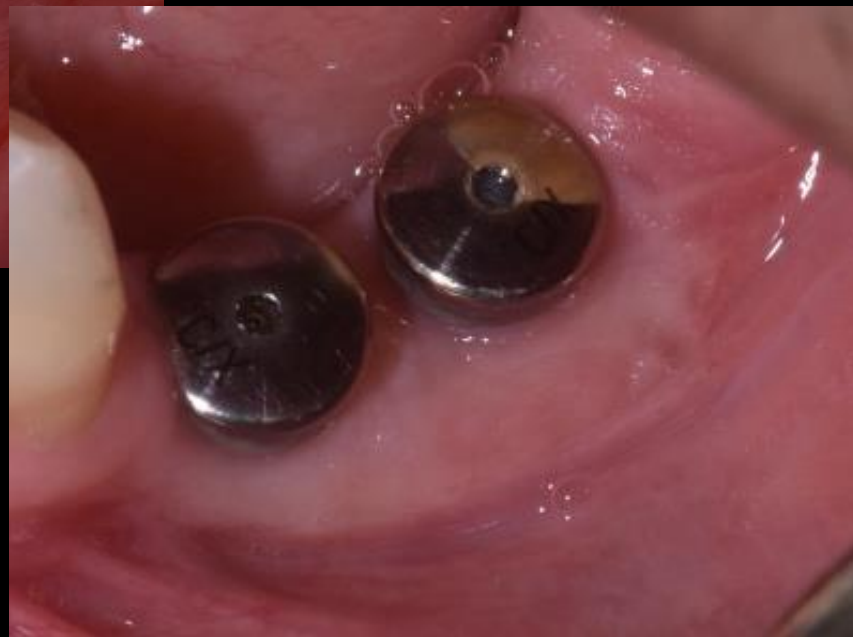

Je vous remercie pour votre attention